



Unusual Bladder Tumor

Dr. Siavash Falahatkar

Prof. of Urology

بیمار خانم 63 ساله ای است
بدون علامت، که در یک سونوگرافی
روتین توده حدود 5 سانتی متری
در مثانه گزارش شده است.







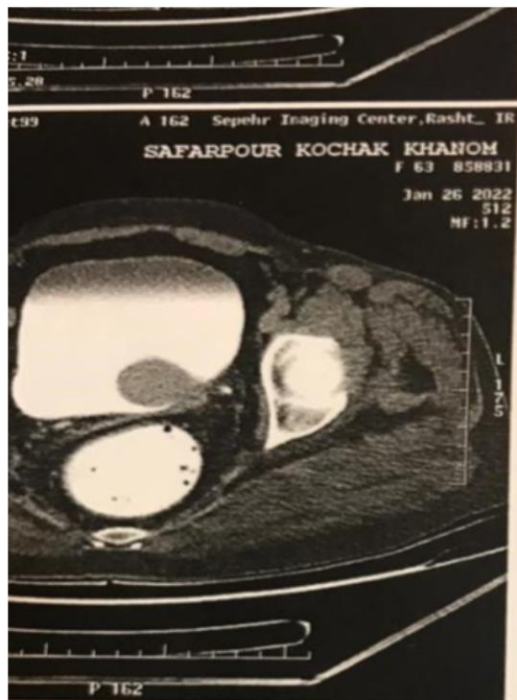

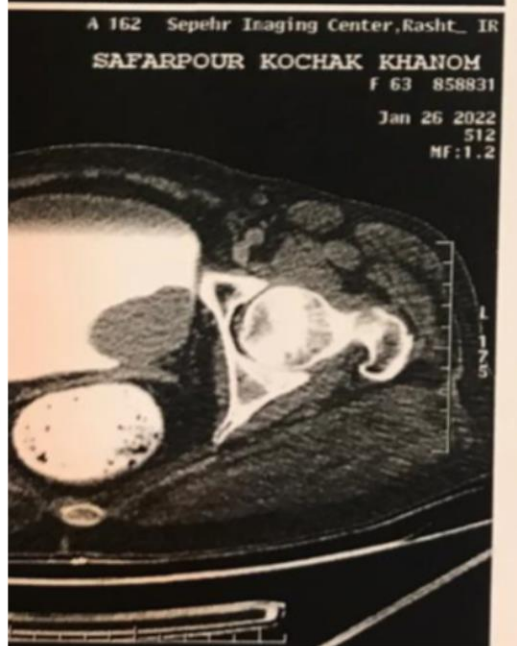

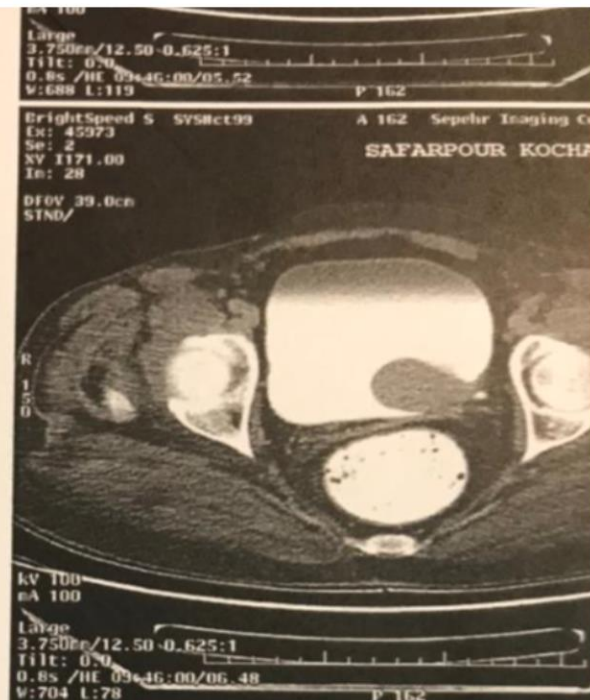

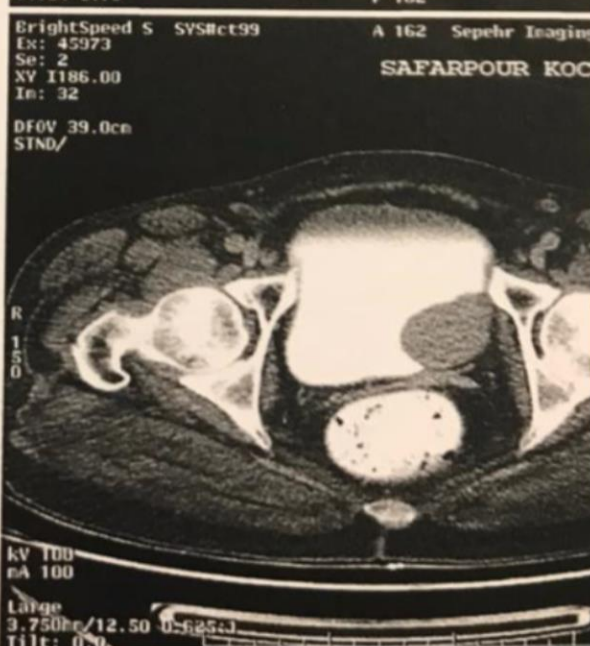

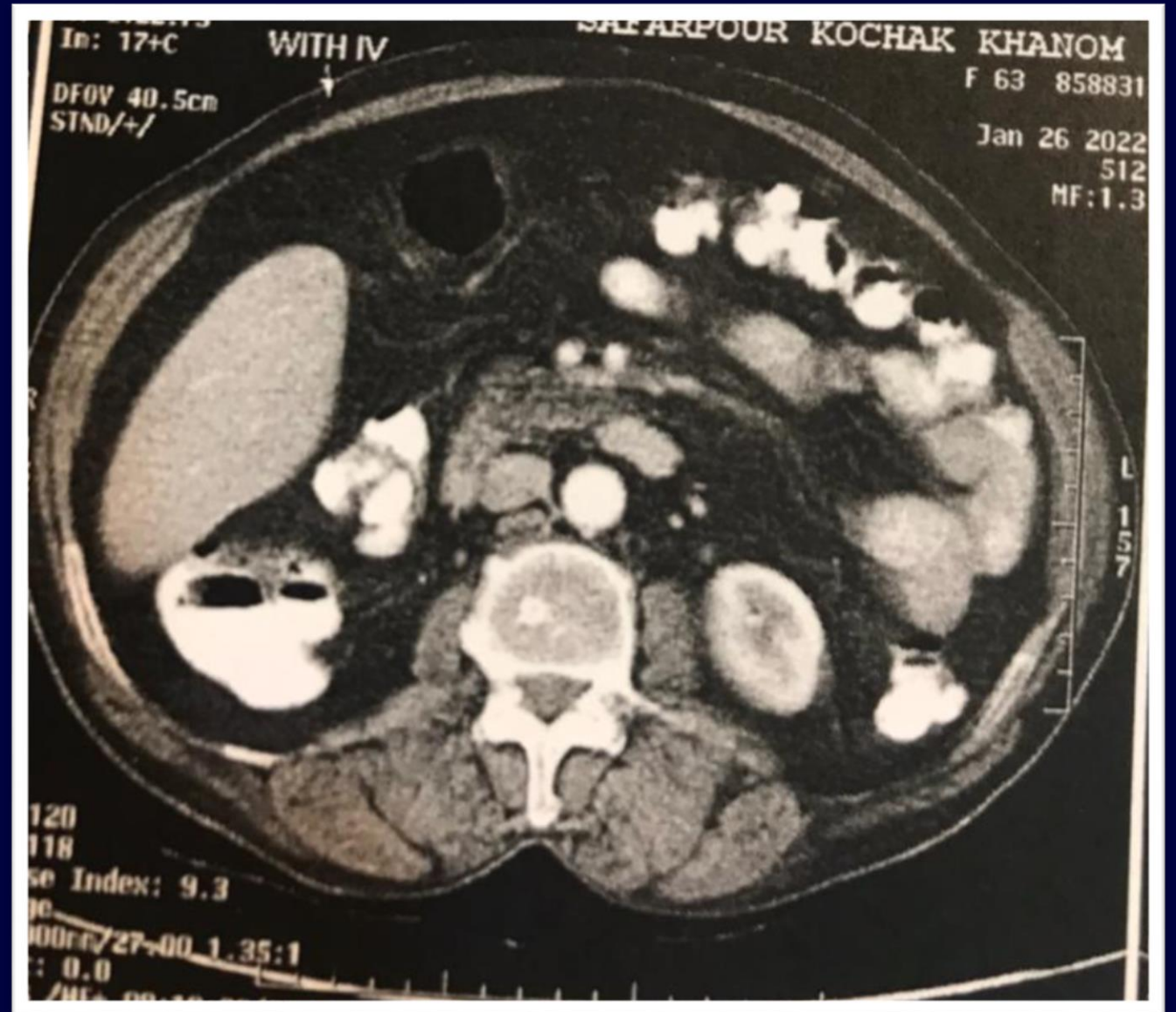

گزارش سی تی

اسکن

- Soft tissue mass in left posterior aspect of the urinary bladder about 52 mm, without obvious nearby perivesical fat stranding, could be suggestive of urinary bladder TCC;
Correlation with cystoscopic finding is recommended.
- A few bilateral iliac chain lymphadenopathies with $SAD \leq 8 \text{ mm}$;
- Liver shows diffuse hypoattenuation infavour of fatty changes but study is negative for mass lesion or metastasis;
- Hysterectomy;
- Some Osteoblastic lesions in L4, L2, L1 & T12 vertebral bodies;
With regard to patient's history and in order to R/O Osteoblastic metastasis, correlation with clinical finding & radioisotope scan is recommended.

TUR-BT



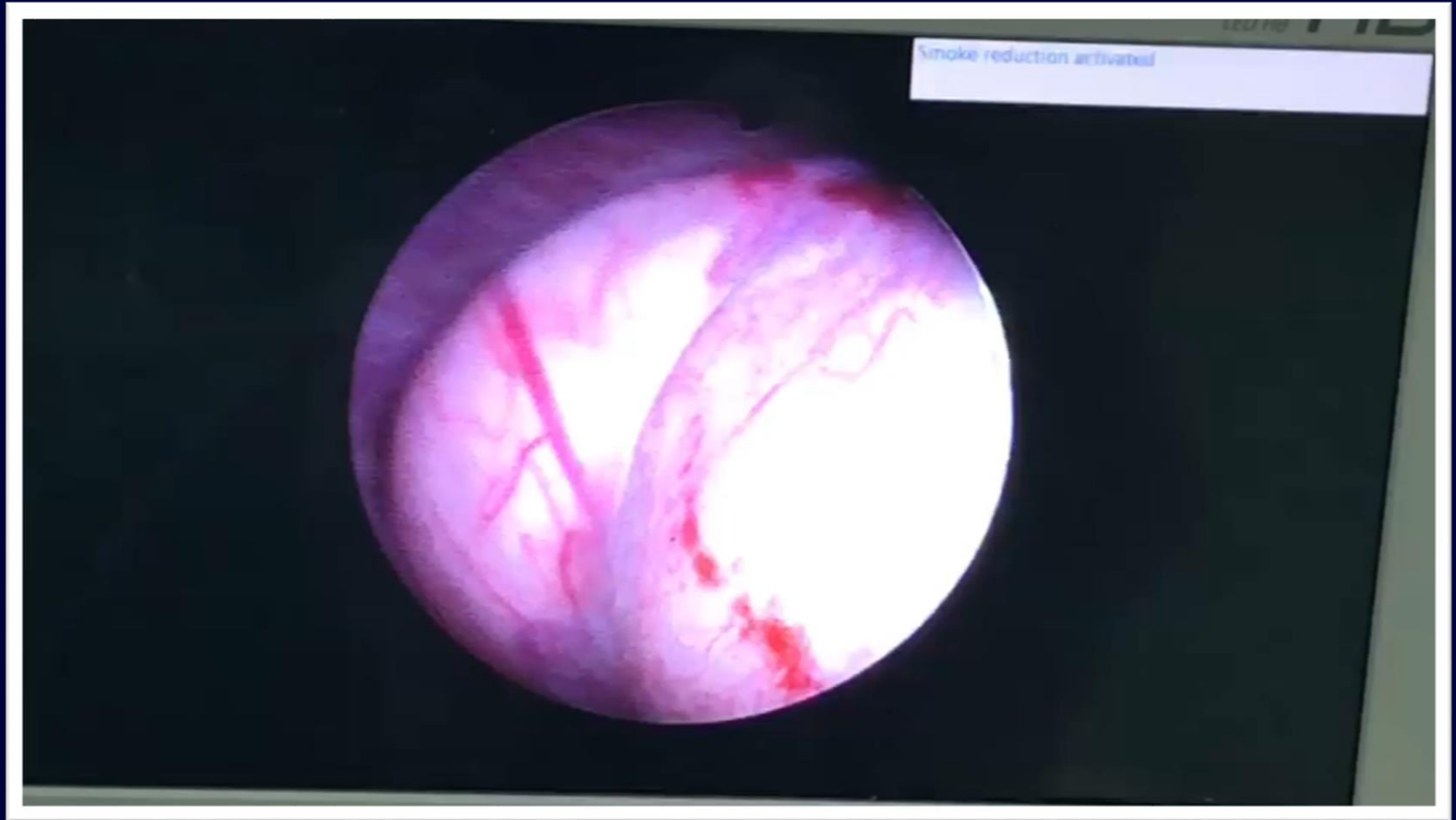

پاتولوژی

- DX: TUR-BT :

- *Spindle cell proliferation with minimal atypia*
- *No tumoral necrosis is identified*
- *No notable mitotic activity are identified*

Dear colleague, Falahatkar :

For exact determination of tumor nature (inc. mesenchymal muscular tumor), IHC study is recommended





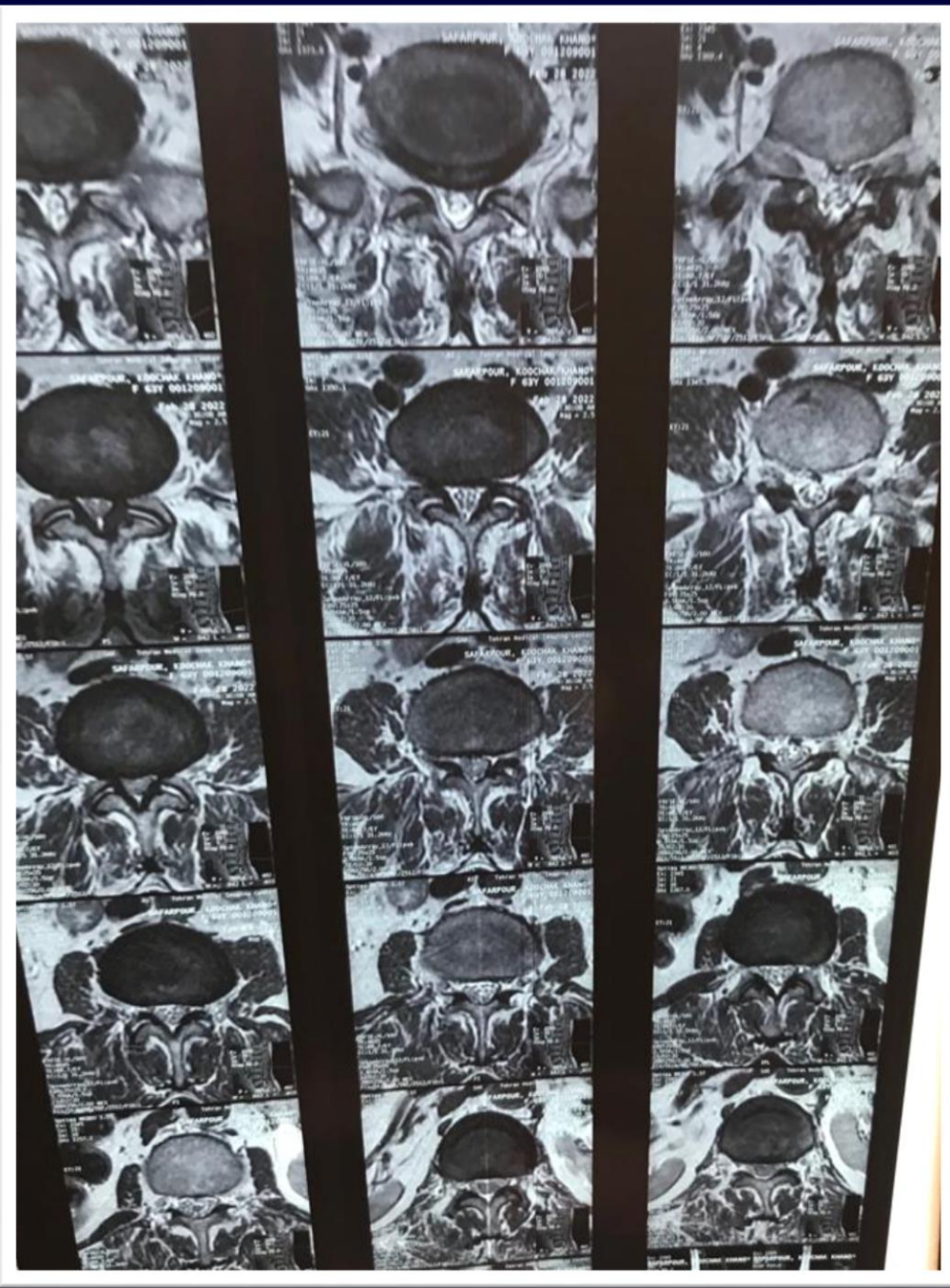

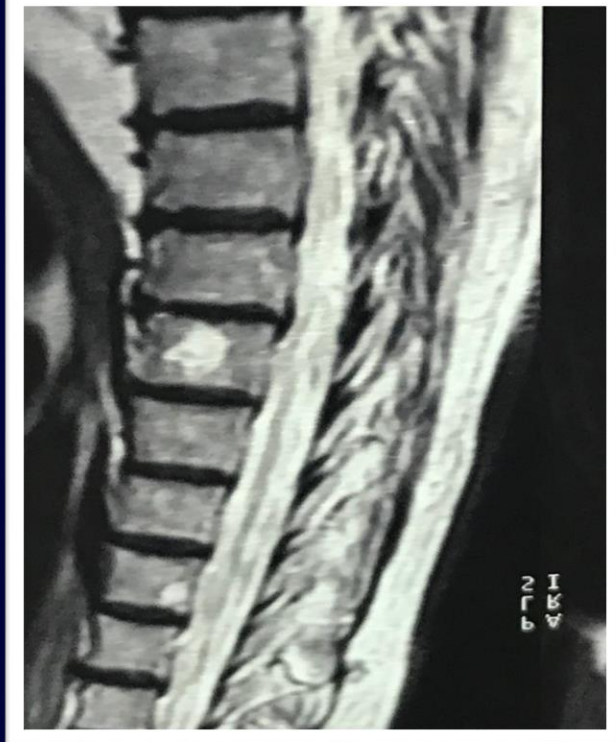

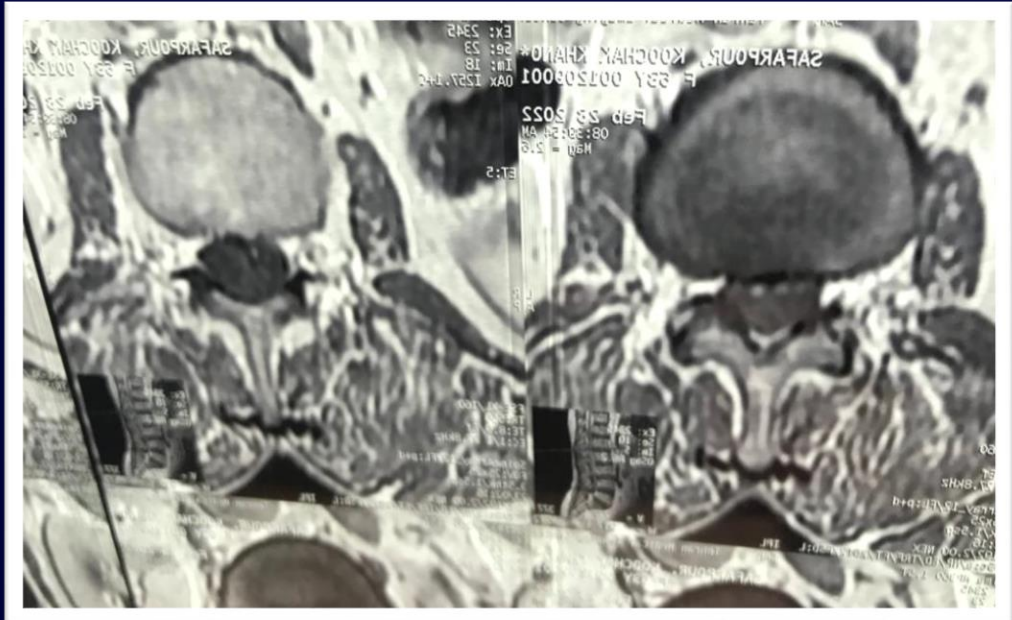

Thanks for your attention

Any questions?